3087(

USNRDL-TR-973 I February 1988

AN ULTRASTRUCTURAL STUDY OF THE DEVELOPMENT of radiation injury in the lung

by T. L. Phillips*



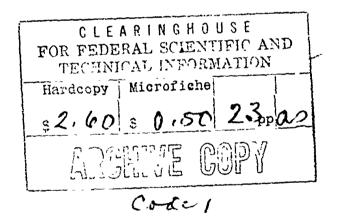

U.S. NAVAL RADIOLOGICAL DEFENSE LABORATORY SAN FRANCISCO - CALIFORNIA - 94135

CELLULAR RADIOBIOLOGY BRANCH G. F. Leong, Head

BIOLOGICAL AND MEDICAL SCIENCES DIVISION D. J. Kimeldorf, Acting Head

ADMINISTRATIVE INFORMATION

This work was accomplished under the Bureau of Medicine and Surgery Task MR005.08-5201, Subtask 1, Technical Objective AW-6, as described in the U. S. Naval Radiological Defense Laboratory Annual Report to the Bureau of Medicine and Surgery (DD FORM 1498) of 31 December 1964. This study was supported through funds provided by the Bureau of Medicine and Surgery, and the Defense Atomic Support Agency under NWER Program A4c, under Subtask 03.035.

*Present address: University of California Medical Center, San Francisco, California.

DDC AVAILABILITY NOTICE

Distribution of this document is unlimited.

Eugene P. Cooper

Eugene P. Cooper Scientific Director D. C. Campbell, CAPT USN

Commanding Officer and Director

ABSTRACT

- 1. Radiation doses of 2000 R were given to the left hemithorax of a group of 25 rats. At intervals of from one hour to one year following irradiation sections or the lung were examined with the electron microscope. The initial site of radiation damage appears to lie chiefly in the endothelium. The endothelium is sloughed and the original endothelial apace is replaced by collagen and mast cell infiltrates. Some capillaries are recanalized by new endothelial cells. Eventually these capillaries attain an appearance similar to that of the original capillary but with a slightly thickened endothelium and basement membrane. If the original capillary architecture is not maintained, massive fibrosis results.
- 2. The mast cell participates extensively in the repair of the radiation damage and is closely associated with collagen and new capillary formation.
- 3. It is stressed that the degree of damage occurring after a given dose of irradiation varies widely and that these observations were made on only small samples of lungs.

SUMMARY

The Problem:

The lung contains one of the richest capillary networks in the body. Its response to radiation should shed light on the response of capillaries in other parts of the body. A butter understanding of the nature of radiation injury and the repair of this injury in the lung could lead to a better understanding of late radiation changes following total body exposures. These studies were conducted at intervals of one day to one year following delivery of 2000 R to the left hemithorax of rats. Samples were studied by means of the electron microscope.

The Findings:

The results indicate that the initial site of radiation injury in the lung at moderate dose levels is in the endothelial cells. Extensive endothelial loss occurs at two to three months following irradiation and the endothelial spaces are filled with collagen and mast cells. Some of the spaces are then recanalized and the resultant capillary has a slightly thickened endothelium and basement membrane. A wide variation was noted in the degree of damage within a lung and between lungs from different animals. Some areas remained unchanged even at one year following irradiation, whereas, in other lungs extensive breakdown and fibrosis was noted.

INTRODUCTION

The lung represents a dose-limiting structure in the radiation treatment of thoracic and shest wall lesions. It contains one of the richest capillary networks in the body. Thus, radiation-induced changes noted within the lung indicate reaction of small vessels in other tissues. Information concerning capillary reactions would lead to a better understanding of residual injury after total body irradiations.

Changes seen in the lung after therapeutic and experimental doses of radiation have been described in several extensive reports (3,4,9). Of the experimental studies on radiation pneumonitis, that of Jennings and Arden (3) is one of the more recent. These studies were limited by the resolution of the light microscope, which did not allow visualization of the detailed structure of the alveolar capillary wall. Neither did it permit accurate identification of the cell types involved in reaction to injury.

Detailed examination of the various components of the alveolar capillary wall was believed possible with the use of the electron microscope. With this instrument, the specific cells involved in the reaction to radiation and in repair of injury could be studied. It

would also enable detailed study of the structure of the regained lung.

MATERIALS AND METHODS

Twenty-five male Sprague-Dawley rats from the specific pathogen-free colony of the U. S. Naval Radiological Defense Laboratory were used. The rats were four months of age and free of any pulmonary infections. Irradiation was performed through a left anterior chest field of 5 x 2.5 cm., using 250 kvp radiation with a HVL of 1.28 mm.

Cu. The animals were anesthetized with Nembutal for the irradiation and their bodies shielded with lead of one-fourth inch thickness. The irradiated volume included the left lung and mediastinum, but not the right lung. A dose of 2000 R was delivered to the midplane of the left chest.

Animals were killed at various periods, ranging from one hour to 12 months after irradiation. Control animals were taken at random from each group and their lungs prepared in a manner similar to that used in the irradiated animals.

For removal of the specimens, ether anesthesia was used and the left hemithorax was opened rapidly. While the animal was still breathing, a small portion of the peripheral zone of the left upper lobe was removed. This specimen was quickly minced in a solution of one per cent osmium tetroxide, buffered with veronal acetate and

containing sucrose, according to the method of Caulfield (1). The tissues were fixed for one hour at room temperature and then embedded in Araldite, as described by Luft (7). Sections were cut with a Porter-Bloom MT-1 microtome using glass knives, mounted unsupported on 200-mesh grids and stained with lead (8) and uranyl acetate. The sections were examined and photographed in an RCA EMU 3 G electron microscope.

RESULTS

In the control animals, the capillary structure, as previously described (6), was seen with thin walls and occasional septal and "dust" cells (Figure 1). The epithelium was separated from the endothelium by a basement membrane about 0.16 micron thick.

ASSESSION OF A DAMAGE PROPAGATION MAKEN MAKEN TO THE STATE OF THE SAME OF THE

In the animals given 2000 R and sacrificed at close intervals, no alteration was noted immediately after the irradiation, the first changes being seen one day later. The alterations noted at first were not widespread and involved only a few per cent of the observed capillaries. The change consisted chiefly of segmental separation of the endothelium from the basement membrane and scattered vacuoles or blebs within the endothelium. No damage was noted in the epithelial covering or in the basement membrane. The changes were less marked at one month and six weeks after the irradiation. Beginning at two months from the time the study was initiated, the endothelial changes became widespread with frequent vacuole formation and endothelial

sloughing (Figure 2). Associated with this was apparent obstruction of capillary spaces by separated endothelium. The basic structure of the alveolus was maintained with no alteration noted in the epithelium or in the basement membrane during this phase. These changes become more marked at three months and were associated with the appearance of plasma cells within the alveolar speta. During the period from three to six months after irradiation, a dynamic process appeared to be occurring, which varied in its progress from one alveolus to another. This process consisted of the complete loss of the endothelial lining of the alveolar capillaries. Following this period, plasma cells appeared in the interstitial space. Numerous mast cells then appeared, intimately associated with collagen. These completely obliterated the previous capillary space while the original basement membrane and epithelial covering were maintained. During this process, the general architecture of the lung remained relatively unchanged, with the relationship of the previous capillary spaces and the alveoli remaining constant (Figure 3).

In areas in which mast cells infiltrated and collagen proliferation was seen, there also appeared to be buds of new capillaries growing into the previous capillary space (Figure 4). They consisted first of cells resembling endothelial cells without a lumen. These cells became rounded and a lumen appeared in the center. The cell was

surrounded by a separate basement membrane, distinct from that remaining under the epithelial lining of the alveolus. These vessels expanded, nearly filling the old alveolar capillary lumen, but a somewhat thickened basement membrane remained (Figure 5). The cytoplasm of these cells was more abundant than the original. These new capillaries resembled connective tissue vessels which had grown into the old endothelial space and again carried blood. In some of the original capillaries, complete replacement with collagen was seen and no new vessels appeared to grow in. Duplicate specimens were taken in a period from three to six months in additional animals. In some of these, even at 2000 R, areas of breakdown were seen in the thin alveolar capillary structure. With this breakdown, there were dissolution of the normal basement membrane and cellular infiltrate with additional mast and epithelial cells. Often, a large amount of fluid and markedly excessive collagen resulted in a greatly widered alveolar septum. In a few animals, large infiltrates and collections of alveolar macrophages were seen. In general, however, at the 2000 R level, the changes were limited to the endothelial lining and its replacement. Specimens taken at six months to one year after irradiation showed diminution in the number of mast cells. Finally, a moderate thickening of the endothelial cells secondary to replacement by connective tissua-type vessels and collagen replacement of some of the old

(10)

मेर्डे _{भावित}

capillary lumena resulted. Increase in thickness of basement membrane was seen at 10 and 12 months after irradiation (Figure 6).

DISCUSSION

Extensive reviews have been published which described the changes in human lungs after radiation therapy. Those of Jennings and Arden (4) and of Warren (9) described initial alterations consisting of non-specific edema, congestion, and atelectasis. The authors stated that the lesions believed to be secondary to radiation consisted of fibrin exudate in the alveoli, epithelial proliferation, and fibrillar thickening of the alveolar septa. In addition, an increased cellularity of the alveolar septa and fibrosis had been noted. Proliferation within the larger blood vessels, particularly endarteritis, had been noted also. Most of the peripheral changes in the lung that have been described were epithelial changes. Most human material is obtained relatively late after irradiation and is associated with secondary factors, such as infection, cardiac disease, and advanced malignancy.

An extensive investigation reported by Jennings and Arden (3), described the changes in rat lungs after irradiation to the entire thorax (3000 R). Many of the animals died. Possibly the changes were more marked and occurred earlier because both lungs had been irradiated simultaneously. These authors described marked congestion in the alveolar septa four days after irradiation, with pulmonary edema

developing by the twelfth day. Early fibrillar thickening of the septa occurred at 17 days. By the sixtieth day, massive septal thickening was present, secondary to edema and to reticulum and cellular infiltrates.

One year after irradiation, marked septal thickening was seen. Epithelial overgrowth and migration with displacement of the capillaries to the surface of the thickened septa were also noted at that time.

The electron microscope allows a much more detailed investigation of the specific lesions that develop after irradiation. Its disadvantage is that only small areas of sampling within the lung and a small number of samples can be studied. Since the initiation of this investigation, two reports (2,5) of the use of the electron microscope have described radiation changes in the lungs of animals after a single-dose irradiation to the thorax. One of these (5) reported that the first sign of damage appeared in the endothelium after doses of 4000 R. The study was terminated at 100 days, however, before wisespread late changes had occurred. An experiment was performed in rabbits by Garbagni, Chiarle, and Bellion (2), who described the effect of 4000 R, using electrons from a 31 Mev betatron with specimens taken at intervals up to 40 days after irradiation. They emphasized the proliferation of connective tissue, which extended even into the alveolar walls, but did not describe endothelial degeneration.

The present study describes changes following irradiation of the

lung in greater detail and for a much longer period than previously reported. It must be emphasized, however, that damage occurred after 2000 R, even in this small group, varied widely, and that only very small portions of the lung were examined in the electron microscope. A reasonably clear picture of the pathogenesis of radiation damage and repair was obtained. However, the damage is expressed initially by the endothelial cells, which begin to reveal signs of cell death as early as one day after irradiation. The number of cells with these changes was small. Extensive changes were not noted until two months after irradiation when an endothelial loss began in the lung. Damage was expressed first by the formation of blebs and by separation of sections of endothelium from the basement membrane. Not all of the capillaries are involved at one time. Apparently, the blood is able to course through those unaffected, while other areas are being damaged. After the loss of the endothelium, plasma cells appear then mast cells, and the ingrowth of new collagen. When basement membrane and epithelial covering are intact and infection is absent, new blood vessels apparently then grow into the old alveolar capillary space. These changes result in recanalization. Some of the capillaries are not recanalized and remain as fibrotic strands. Apparently, from the specimens obtained at ten months and at one year, the resultant reformed alveclar capillaries are somewhat dilated and their endothelia somewhat thickened.

The basement membrane is thickened as much as four times normal in some areas and contains collagen fibers. Initially, the new capillaries give the appearance of definite connective tissue vessels with their own basement membrane. At later dates they have been transformed into capillaries similar to the type found in the lung.

The changes described do not occur in all areas of the lung and are not present in all specimens. They may be much more severe, perhaps because of intervening atelectasis or infection. The role of the mast cell in the repair process appears extensive but whether it produces collagen or is only associated with healing is not clear. When more extensive damage is present, the barrier of the epithelial basement membrane is broken down. This allows an enlargement of the spetum with extensive mast cell and septal cell proliferation and collagen production. Consolidation can be massive, resembling a sheet of connective tissue with complete loss of the original architecture. When extensive damage has occurred, large numbers of alveolar macrophages are seen in the area. With intact basic alveolar architecture, no macrophage infiltrates are noted. In these instances, the cells seen chiefly are plasma cells associated with the initial damage, and mast cells associated with the repair and recanalization plases.

SUMMARY

Radiation doses of 2000 R were given to the left hemithorax of

rats. At intervals from one hour to one year after irradiation, the lungs were studied with the electron microscope.

The initial site of radiation damage appears to lie chiefly in the endothelium. The endothelium is sloughed and the original endothelial space replaced by collagen and mast cell infiltrate. Some capillaries are recanalized by new endothelial cells. Eventually they attain an appearance similar to that of the original capillary but with a somewhat thickened endothelium and basement membrane. If the original capillary alveolar architecture is not maintained, massive fibrosis results with an obviously nonfunctional lung. When it is maintained and recanalization occurs, a functional unit results.

The mast cell participates greatly in the repair of the radiation damage and is closely associated with collagen and new capillary formation.

It is stressed that the degree of damage occurring after a given dose varies widely and that these observations were made on only small samples of lungs.

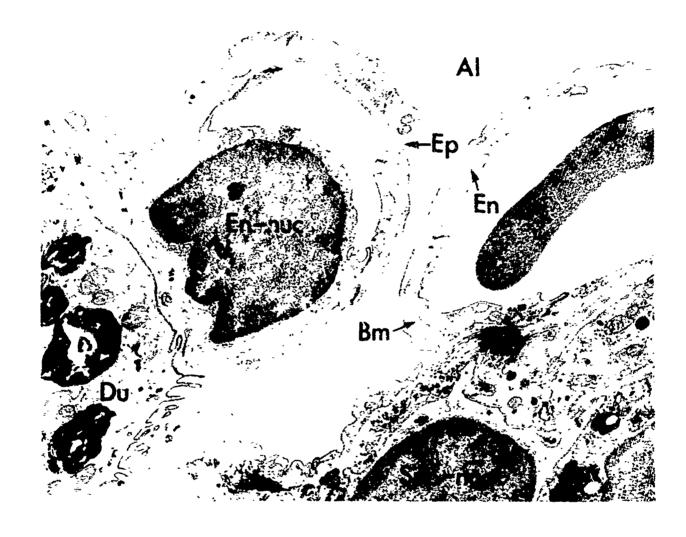

Fig. 1. Normal adult rat lung. Note the nucleus of an endothelial cell (En-nuc) and of a septal cell (Sep-nuc). A "dust cell" (Du) is adjacent to 1 of the 2 alveolar capillaries. The basement membrane (Bm) of the capillaries is covered by an inner layer of endothelium (En) and an outer layer of epithelium (Ep) which are thin in area adjacent to the alveolus (Al). 7,000 X.

Fig. 2. Ret lung 2 months after 2,000 R. Note that the endothelium (En) has formed a bleb (Bl) and is separated from the basement membrane (Bm) in most of its circumference. 10,000X.



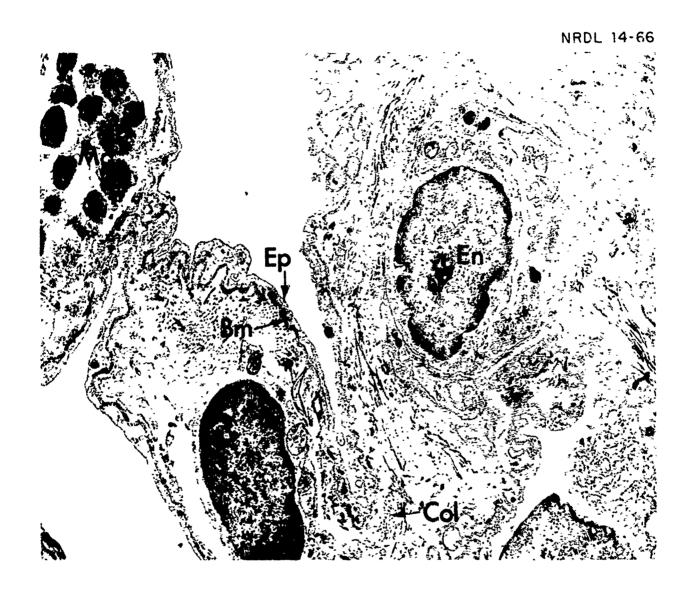

Fig. 3. Rat lung 6 months after 2,000 R. Note that the alveolar capillary has an intact epithelium (Ep) and basement membrane (Bm). The vascular lumen has been replaced by a mast cell (Ma), collagen (Col), and endothelial cells (En), one of which shows early canalization. 7,000 X.

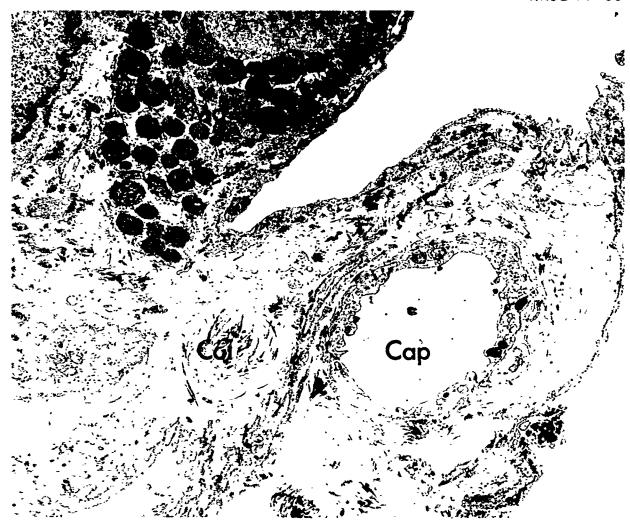

Fig. 4. Rat lung 6 months after 2,000 R. Note the intace epithelium (Ep) and basement membrane (Bm). The original endothelium (En) is absent. The lumen contains collagen (Col), a mast cell (Ma), and a new capillary (Cap). 6,000 X.

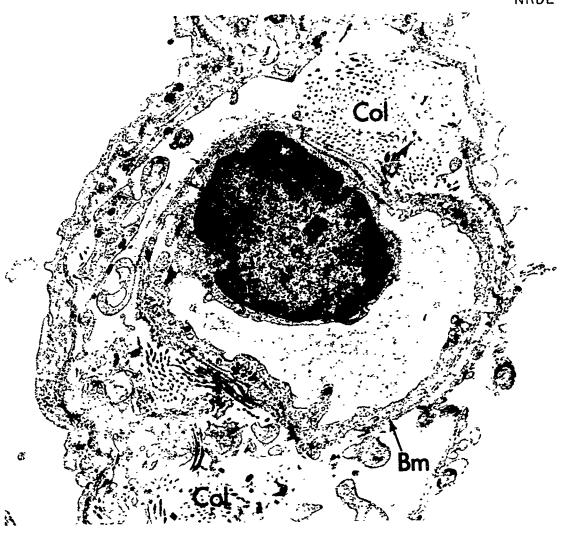

Fig. 5. Rat lung 8 months after 2,000 R. A new capillary (Cap) has enlarged to fill the original lumen. A second basement membrane (Bm) and excess collagen (Col) remain. 7,000 X.

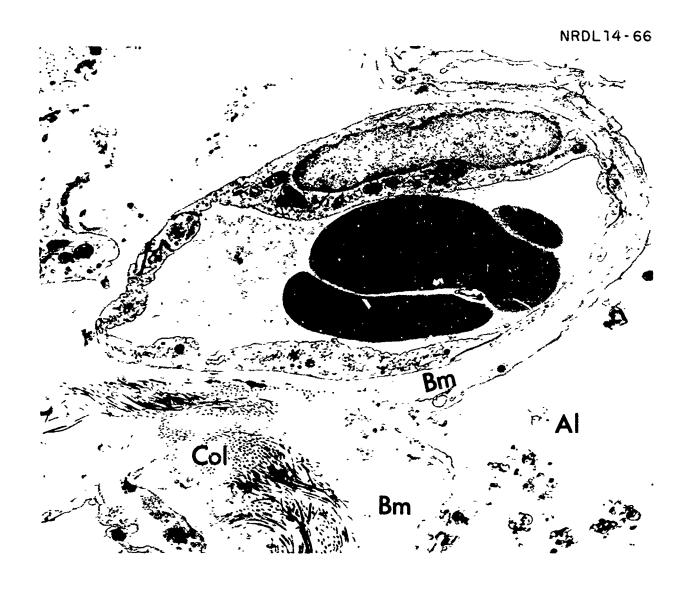

Fig. 6. Rat lung 10 months after 2,000 R. The epithelium (Ep) and basic architecture of capillary (Cap) remains. A portion of the lumen is filled with collagen (Col) and excess basement membrane material (Bm). Note the marked residual thickening of the basement membrane (Bm) around the capillary (Cap). The alveolar space (Al) contains some debris. 7,000 X.

REFERENCES

- J. B. Caulfield: Effects of Varying the Vehicle for O₈04 in Tissue Fixation. J. Biophys. Biochem. Cytol. 3:827-830, 1957.
- 2. R. Garbagni, S. Chiarle, and B. Bellion: Osservazioni sull'ultrastruttura del polmone irradiato. Minerva Nucl. 8:245-252, 1964.
- 3. F. L. Jennings and A. Arden: Development of Experimental Radiation Pneumonitis. Arch. Path. 71:437-446, 1961.
- 4. F. L. Jennings and A. Arden: Development of Radiation Pneumonitis.

 Time and Dose Factors. Arch. Path. 14:351-360, 1962.
- 5. F. L. Jennings and R. A. Turner: Radiosensitivity of Epithelium and Endothelium in the Lungs. Rad. Res. 22:201, 1964.
- 6. H. E. Karrer: Ultrastructure of Mouse Lung; General Architecture of Capillary and Alveolar Walls. J. Biophys. Biocnem. Cytol. 2: 241-252, 1956.
- 7. J. H. Luft: Improvements in Epoxy Resin Embedding Methods. J. Biophys. Biochem. Cytol. 9:409-414, 1961.
- 8. E. S. Reynolds: The Use of Lead Citrate at High pH as an Electron-opaque Stain in Electron Microscopy. J. Cell. Biol. 17:208-212, 1963.
- 9. S. Warren: Effects of Radiation on Normal Tissues. Arch. Path. 34:917, 1942.

UNCLASSIFIED Security Classification

Observed the second of the body of abstract and indexing smoothers must be entered when the warral report a Charactery 10 CHEMINATOR ACTIVITY Comparison which 10 CHEMINATOR ACTIVITY 10 CHE	DOCUMENT CO	NTROL DATA - R&	D					
UNCLASSIFIED 1 PROPORT VITE AN ULTRASTRUCTURAL STUDY OF THE DEVELOPMENT OF RADIATION INJURY IN THE LUNG: A DESCRIPTIVE NOTES (Type of report and Inclusive dates) 5 AUTHOR(5) (Less name. Notes name. Invites) Phillips, Theodore L. 6 REPORT DATE 1 April 1966 5 CONTACT OR GRANT NO MROD 5.08-5201, Subtask 1, Technical Objective AN-6 MER Aic, Subtask 03.035 10 AVAILABILITY/LIBITATION NOTICES Distribution of this document is unlimited. 11 SUPPLEMENTARY NOTES 12 SPONSORING MILITARY ACTIVITY Pureau of Nedicine and Surgery, Washington, D. C. 20395 and Defense Atomic Support Agency, Washington, D. C. 20301 13 ABSTRACI, Radiation doses of 2000 R were given to the left hemithorax of a group of 25 rats. At intervals of from one hour to one year following irrudiation sections of the lung were examined with the electron microscope. The initial site of radiation damage appears to lie chiefly in the endothelium. In endothelium is sloughed and the original endothelial space is replaced by collagen and mast cell infilitrates. Some capillaries are recanalized by new endothelial cells. Eventually these capillaries are recanalized by new endothelial cells. 2. The mast cell participates extensively in the repair of the radiation damage and is closely associated with collagen and new capillary formation. 3. It is stressed that the degree of damage occurring after a given dose of irradiation varies widely and that these observations were made on only small samples of lungs.	(Security classification of title body of abstract and index							
San Francisco, California 94135) REPORT INLE AN ULTRASTRUCTURAL STUDY OF THE DEVELOPMENT OF RADIATION INJURY IN THE LUNG: 4 DESCRIPTIVE NOTES (Type of report and inclusive dates) 5 AUTHOR(5) (Less name. (incl name. (initial)) Phillips, Theodore L. 6 REPORT DATE 1 April 1966 27 27 9 0 0 0 of REPS 9 9 8 CONTRACT OR GRANT NO 10 PROJECT NO 10 AVAILABILITY/LUNITATION NOTICES Distribution of this document is unlimited. 11 SUPPLEMENTARY NOTES 11 ABSTRACT, Radiation doses of 2000 R were given to the left hemithorax of a group of 25 rats. At intervals of from one hour to one year following irradiation sections of the lung were examined with the electron microscope. The initial site of radiation damage appears to lie chiefly in the endothelium. The endothelium is sloughed and the original endothelial spece is replaced by collagen and mast cell infiltrates. Some capillaries are recanalized by new endothelial cells. 2 The mast cell participates extensively in the repair of the radiation damage and is closely associated with collagen and new capillary formation. 3. It is stressed that the degree of damage occurring after a given dose of irradiation varies widely and that these observations were made on only small samples of lungs.	·							
AN ULTRASTRUCTURAL STUDY OF THE DEVELOPMENT OF RADIATION INJURY IN THE LUNG: **DESCRIPTIVE NOTES (Type of report and Inclusive dates)* **AUTHOR(S) (Less trame. Instrume. Institut)* Phillips, Theodore L. **REPORT DATE 27 9 **AUTHOR(S) (Less trame. Institut)* Phillips, Theodore L. **REPORT DATE 27 **APPLICATION COMPANY TO CANANT NO SEA CONTACT OR CRANT NO SEA CONTACT NO SEA C								
AN ULTRASTRUCTURAL STUDY OF THE DEVELOPMENT OF RADIATION INJURY IN THE LUNG: **DESCRIPTIVE NOTES (Type of report and inclusive dates)* **AUTHOR(3) (Lest name. Institute. Institute)* Phillips, Theodore L. **REPORT DATE** 1 April 1966 2 Secontract on Grants no MROO5.08-5201, Subtask 1, Technical Objective AN-6 NMER Ake, Subtask 03.035 **AUTHOR(3) (Lest name. Institute)* Distribution of this document is unlimited. **It SUPPLEMENTARY NOTES** 12 SPONSORING MILITARY ACTIVITY Bureau of Medicine and Surgery, Washington, D. C. 20390 and Defense Atomic Support Agency, Washington, D. C. 20390 and Defense Atomic Support Agency, Washington, D. C. 20390 and Defense Atomic Support Agency, Washington, D. C. 20310 is an appearance in the left hemithorax of a group of 25 rats. At intervals of from one hour to one year following irrudiation sections of the lung were examined with the electron microscope. The initial site of radiation damage appears to lie chiefix in the endothelium. The endothelium is sloughed and the original large station an appearance similar to that of the original capillary these capillaries are recanalized by new endothelial calls. Eventually these capillaries attain an appearance similar to that of the original capillary these capillaries attain an appearance similar to that of the original capillary architecture is not maintained, massive fibrosis results. 2. The mast cell participates extensively in the repair of the radiation damage and is closely associated with collagen and new capillary formation. 3. It is stressed that the degree of damage occurring after a given dose of irradiation varies widely and that these observations were made on only small samples of lungs.			20 GROUP					
A DESCRIPTIVE NOTES (Type of report and inclusive dates) 5 AUTHON(5) (Less name, incl name, inclision) Phillips, Theodore L. 6 REPORT DATE 1 April 1966 5. CONTRACT OR GRANT NO MROO5.08-5201, Subtask 1, Technical Objective AN-6 NER AHC, Subtask 03.035 10 AVAILABILITY/LIMITATION NOTICES Distribution of this document is unlimited. 11 SUPPLEMENTARY NOTES 12 SPONSORING MILITARY ACTIVITY Bureau of Nedictine and Surgery, Washington, D. C. 20390 and Defense Atomic Support Agency, Washington, D. C. 20301 13 ABSTRACT, Radiation doses of 2000 R were given to the left hemithorax of a group of 25 rats. At intervals of from one hour to one year following irradiation sections of the lung were examined with the electron microscope. The initial site of radiation damage appears to lie chiefly in the endethelium. The endothelium is sloughed and the original endothelial space is replaced by collagen and mast cell infiltrates. Some capillaries are recanalized by new endothelial cells. Eventually these capillaries are recanalized by new endothelial cells. 2. The mast cell participates extensively in the repair of the radiation damage and is closely associated with collagen and new capillary formation. 3. It is stressed that the degree of damage occurring after a given dose of irradiation varies widely and that these observations were made on only small samples of lungs.	3 REPORT TITLE							
A DESCRIPTIVE NOTES (Type of report and inclusive dates) 5 AUTHON(5) (Less name, incl name, inclision) Phillips, Theodore L. 6 REPORT DATE 1 April 1966 5. CONTRACT OR GRANT NO MROO5.08-5201, Subtask 1, Technical Objective AN-6 NER AHC, Subtask 03.035 10 AVAILABILITY/LIMITATION NOTICES Distribution of this document is unlimited. 11 SUPPLEMENTARY NOTES 12 SPONSORING MILITARY ACTIVITY Bureau of Nedictine and Surgery, Washington, D. C. 20390 and Defense Atomic Support Agency, Washington, D. C. 20301 13 ABSTRACT, Radiation doses of 2000 R were given to the left hemithorax of a group of 25 rats. At intervals of from one hour to one year following irradiation sections of the lung were examined with the electron microscope. The initial site of radiation damage appears to lie chiefly in the endethelium. The endothelium is sloughed and the original endothelial space is replaced by collagen and mast cell infiltrates. Some capillaries are recanalized by new endothelial cells. Eventually these capillaries are recanalized by new endothelial cells. 2. The mast cell participates extensively in the repair of the radiation damage and is closely associated with collagen and new capillary formation. 3. It is stressed that the degree of damage occurring after a given dose of irradiation varies widely and that these observations were made on only small samples of lungs.	AN ULTRASTRUCTURAL STUDY OF THE DEVELO	PMENT OF RADIA	FION INJURY IN THE LUNG:					
Phillips, Theodore L. REPORT DATE 1 April 1966 27 TOTAL NO OF PAGES 9 PROJECT NO MROO5.08-5201, Subtask 1, Technical Objective AM-6 NWER AM-6, Subtask 03.035 MY AVAILABILITY/LIMITATION NOTICES Distribution of this document is unlimited. 11 SUPPLEMENTARY NOTES 12 SPONSORING MILITARY ACTIVITY Rureau of Medicine and Surgery, Washington, D. C. 20390 and Defense Atomic Support Agency, Washington, D. C. 20390. 13 ABSTRACT, Radiation doses of 2000 R were given to the left hemithorax of a group of 25 rats. At intervals of from one hour to one year following irradiation sections of the lung were examined with the electron microscope. The initial site of radiation damage appears to lie chiefly in the endothelium. The endothelium is sloughed and the original endothelial space is replaced by collagen and mast cell infiltrates. Some capillaries are recannlized by new endothelial cells. Eventually these capillaries attain an appearance similar to that of the original capillary but with a slightly thickened endothelium and basement membrane. If the original capillary architecture is not maintained, massive fibrosis results. 2. The mast cell participates extensively in the repair of the radiation damage and is closely associated with collagen and new capillary formation. 3. It is stressed that the degree of damage occurring after a given dose of irradiation varies widely and that these observations were made on only small samples of lungs.								
Phillips, Theodore L. REPORT DATE 1 April 1966 27 TOTAL NO OF PAGES 9 PROJECT NO MROO5.08-5201, Subtask 1, Technical Objective AM-6 NWER AM-6, Subtask 03.035 MY AVAILABILITY/LIMITATION NOTICES Distribution of this document is unlimited. 11 SUPPLEMENTARY NOTES 12 SPONSORING MILITARY ACTIVITY Rureau of Medicine and Surgery, Washington, D. C. 20390 and Defense Atomic Support Agency, Washington, D. C. 20390. 13 ABSTRACT, Radiation doses of 2000 R were given to the left hemithorax of a group of 25 rats. At intervals of from one hour to one year following irradiation sections of the lung were examined with the electron microscope. The initial site of radiation damage appears to lie chiefly in the endothelium. The endothelium is sloughed and the original endothelial space is replaced by collagen and mast cell infiltrates. Some capillaries are recannlized by new endothelial cells. Eventually these capillaries attain an appearance similar to that of the original capillary but with a slightly thickened endothelium and basement membrane. If the original capillary architecture is not maintained, massive fibrosis results. 2. The mast cell participates extensively in the repair of the radiation damage and is closely associated with collagen and new capillary formation. 3. It is stressed that the degree of damage occurring after a given dose of irradiation varies widely and that these observations were made on only small samples of lungs.								
Phillips, Theodore L. REPORT DATE 1 April 1966 2.7 TOTAL NO OF PACES 2.7 DOING OF PACES 2.7 DOING NOT PACES 2.7 DOING NOT NOW DEFINITION A PROJECT NO MROO5.08-5201, Subtask 1, Technical Objective AM-6 MNER A4c, Subtask 03.035 MORA A4c, Subtask 03.035 Distribution of this document is unlimited. 11 SUPPLEMENTARY NOTES Distribution doese of 2000 R were given to the left hemithorax of a group of 25 rats. At intervals of from one hour to one year following irradiation sections of the lung were examined with the electron microscope. The initial site of radiation damage appears to lie chiefly in the endothelium. The endothelium is sloughed and the original endothelial space is replaced by collagen and mast cell infiltrates. Some capillaries are reconalized by new endothelial cells. Eventually these capillaries attain an appearance similar to that of the original capillary architecture is not maintained, massive fibrosis results. 2. The mast cell participates extensively in the repair of the radiation damage and is closely associated with collagen and new capillary formation. 3. It is stressed that the degree of damage occurring after a given dose of irradiation varies widely and that these observations were made on only small samples of lungs.	4. DESCRIPTIVE NOTES (Type of report and inclusive dates)							
Phillips, Theodore L. REPORT DATE 1 April 1966 2.7 TOTAL NO OF PACES 2.7 DOING OF PACES 2.7 DOING NOT PACES 2.7 DOING NOT NOW DEFINITION A PROJECT NO MROO5.08-5201, Subtask 1, Technical Objective AM-6 MNER A4c, Subtask 03.035 MORA A4c, Subtask 03.035 Distribution of this document is unlimited. 11 SUPPLEMENTARY NOTES Distribution doese of 2000 R were given to the left hemithorax of a group of 25 rats. At intervals of from one hour to one year following irradiation sections of the lung were examined with the electron microscope. The initial site of radiation damage appears to lie chiefly in the endothelium. The endothelium is sloughed and the original endothelial space is replaced by collagen and mast cell infiltrates. Some capillaries are reconalized by new endothelial cells. Eventually these capillaries attain an appearance similar to that of the original capillary architecture is not maintained, massive fibrosis results. 2. The mast cell participates extensively in the repair of the radiation damage and is closely associated with collagen and new capillary formation. 3. It is stressed that the degree of damage occurring after a given dose of irradiation varies widely and that these observations were made on only small samples of lungs.	S. AUTHORS) (Leat rome (Leat rome (Leat to	· · · · · · · · · · · · · · · · · · ·						
** REPORT DATE 1 April 1966 27 9 ONIGNATOR'S REPORT NOMBER(3) USNRDL-TR-973 USNRDL-TR-973 *** ONIGNATOR'S REPORT NOMBER(3) USNRDL-TR-973 *** ONIGNATOR'S REPORT NOMBER(3) USNRDL-TR-973 **** ONIGNATOR'S REPORT NOMBER(3) USNRDL-TR-973 ***** ****** ***** ***** ***** ****	5 AUTHOR(3) (Less name, list name, initial)							
11 April 1966 8. CONTRACT OR GRANT NO MROOS, 08-5201, Subtask 1, Technical Objective AW-6 MNER AHc, Subtask 03.035 10 AVAILABILITY/LIMITATION NOTICES Distribution of this document is unlimited. 11 SUPPLEMENTARY NOTES 12 SPONSORING MILITARY ACTIVITY Bureau of Medicine and Surgery, Washington, D. C. 20300 and Defense Atomic Support Agency, Washington, D. C. 20300 and Defense Atomic Support Agency, Washington and Surgery of 25 rats. At intervals of from one hour to one year following irradiation sections of the lung were examined with the electron microscope. The initial site of radiation damage appears to lie chiefiy in the endothelium. The endothelium is sloughed and the original endothelial space is replaced by collagen and mast cell infiltrates. Some capillaries are recanalized by new endothelial cells. Eventually these capillaries attain an appearance similar to that of the original capillary but with a slightly thickened endothelium and basement membrane. If the original capillary architecture is not maintained, massive fibrosis results. 2. The mast cell participates extensively in the repair of the radiation damage and is closely associated with collagen and new capillary formation. 3. It is stressed that the degree of damage occurring after a given dose of irradiation varies widely and that these observations were made on only small samples of lungs.	Phillips, Theodore L.							
11 April 1966 8. CONTRACT OR GRANT NO MROOS, 08-5201, Subtask 1, Technical Objective AW-6 MNER AHc, Subtask 03.035 10 AVAILABILITY/LIMITATION NOTICES Distribution of this document is unlimited. 11 SUPPLEMENTARY NOTES 12 SPONSORING MILITARY ACTIVITY Bureau of Medicine and Surgery, Washington, D. C. 20300 and Defense Atomic Support Agency, Washington, D. C. 20300 and Defense Atomic Support Agency, Washington and Surgery of 25 rats. At intervals of from one hour to one year following irradiation sections of the lung were examined with the electron microscope. The initial site of radiation damage appears to lie chiefiy in the endothelium. The endothelium is sloughed and the original endothelial space is replaced by collagen and mast cell infiltrates. Some capillaries are recanalized by new endothelial cells. Eventually these capillaries attain an appearance similar to that of the original capillary but with a slightly thickened endothelium and basement membrane. If the original capillary architecture is not maintained, massive fibrosis results. 2. The mast cell participates extensively in the repair of the radiation damage and is closely associated with collagen and new capillary formation. 3. It is stressed that the degree of damage occurring after a given dose of irradiation varies widely and that these observations were made on only small samples of lungs.								
MROO5.08-5201, Subtask 1, Technical Objective AN-6 NWER AHC, Subtask 03.035 Distribution of this document is unlimited. 11 SUPPLEMENTARY NOTES 12 SPONSORING MILITARY ACTIVITY Bureau of Medicine and Surgery, Washington, D. C. 20390 and Defense Atomic Support Agency, Washington, D. C. 20301 13 ABSTRACT, Radiation doses of 2000 R were given to the left hemithorax of a group of 25 rats. At intervals of from one hour to one year following irradiation sections of the lung were examined with the electron microscope. The initial site of radiation damage appears to lie chiefly in the endothelium. The endothelium is sloughed and the original endothelial space is replaced by collagen and mast cell infiltrates. Some capillaries are recanalized by new endothelial cells. Eventually these capillaries attain an appearance similar to that of the original capillary but with a slightly thickened endothelium and basement membrane. If the original capillary architecture is not maintained, massive fibrosis results. 2. The mast cell participates extensively in the repair of the radiation damage and is closely associated with collagen and new capillary formation. 3. It is stressed that the degree of damage occurring after a given dose of irradiation varies widely and that these observations were made on only small samples of lungs.	6 REPORT DATE	7. TOTAL NO OF F	AGES 75 NO OF REFS					
MROO5.08-5201, Subtask 1, Technical Objective AW-6 WHER AHC, Subtask 03.035 10 AVAILABILITY/LIMITATION NOTICES Distribution of this document is unlimited. 11 SUPPLEMENTARY NOTES 12 SPONSORING MILITARY ACTIVITY ENGRED AND MILITARY ACTIVITY ENGRED AND MILITARY ACTIVITY ENGRED OF MEMORY Washington, D. C. 20301 13 ABSTRACT. Radiation doses of 2000 R were given to the left hemithorax of a group of 25 rats. At intervals of from one hour to one year following irradiation sections of the lung were examined with the electron microscope. The initial site of radiation damage appears to lie chiefly in the endothelium. The endothelium is sloughed and the original endothelial space is replaced by collagen and mast cell infiltrates. Some capillaries are recanalized by new endothelial cells. Eventually these capillaries attain an appearance similar to that of the original capillary but with a slightly thickened endothelium and basement membrane. If the original capillary architecture is not maintained, massive fibrosis results. 2. The mast cell participates extensively in the repair of the radiation damage and is closely associated with collagen and new capillary formation. 3. It is stressed that the degree of damage occurring after a given dose of irradiation varies widely and that these observations were made on only small samples of lungs.	1 April 1966	27	9					
MROO5.08-5201, Subtask 1, Technical Objective AW-6 NWER Akc, Subtask 03.035 10 AVAILABILITY/LIMITATION NOTICES Distribution of this document is unlimited. 11 SUPPLEMENTARY NOTES 12 SPONSORING MILITARY ACTIVITY Bureau of Medicine and Surgery, Washington, D. C. 20390 and Defense Atomic Support Agency, Washington, D. C. 20301 13 ABSTRACI. Radiation doses of 2000 R were given to the left hemithorax of a group of 25 rats. At intervals of from one hour to one year following irradiation sections of the lung were examined with the electron microscope. The initial site of radiation damage appears to lie chiefly in the endothelium. The endothelium is sloughed and the original endothelial space is replaced by collagen and mast cell infiltrates. Some capillaries are recanalized by new endothelial cells. Eventually these capillaries attain an appearance similar to that of the original capillary but with a slightly thickened endothelium and basement membrane. If the original capillary architecture is not maintained, massive fibrosis results. 2. The mast cell participates extensively in the repair of the radiation damage and is closely associated with collagen and new capillary formation. 3. It is stressed that the degree of damage occurring after a given dose of irradiation varies widely and that these observations were made on only small samples of lungs.	8a. CONTRACT OR GRANT NO	9a ORIGINATOR'S REPORT NUMBER(5)						
MROO5.08-5201, Subtask 1, Technical Objective AM-6 NWER ALC, Subtask 03.035 10 AVAILABILITY/LIMITATION NOTICES Distribution of this document is unlimited. 11 SUPPLEMENTARY NOTES 12 SPONSCRING MULITARY ACTIVITY Bureau of Medicine and Surgery, Washington, D. C. 20390 and Defense Atomic Support Agency, Washington, D. C. 20301 13 ABSTRACT, Radiation doses of 2000 R were given to the left hemithorax of a group of 25 rats. At intervals of from one hour to one year following irradiation sections of the lung were examined with the electron microscope. The initial site of radiation damage appears to lie chiefly in the endothelium is sloughed and the original endothelial space is replaced by collagen and mast cell infiltrates. Some capillaries are recanalized by new endothelial cells. Eventually these capillaries attain an appearance similar to that of the original capillary but with a slightly thickened endothelium and basement membrane. If the original capillary architecture is not maintained, massive fibrosis results. 2. The mast cell participates extensively in the repair of the radiation damage and is closely associated with collagen and new capillary formation. 3. It is stressed that the degree of damage occurring after a given dose of irradiation varies widely and that these observations were made on only small samples of lungs.		USNRDL-TR-973						
Objective AW-6 NWER Akc, Subtask 03.035 10 AVAILABILITY/LIMITATION NOTICES Distribution of this document is unlimited. 11 SUPPLEMENTARY NOTES 12 SPONSORING MILITARY ACTIVITY Bureau of Medicine and Surgery, Washington, D. C. 20390 and Defense Atomic Support Agency, Washington, D. C. 20301 13 ABSTRACI, Radiation doses of 2000 R were given to the left hemithorax of a group of 25 rats. At intervals of from one hour to one year following irradiation sections of the lung were examined with the electron microscope. The initial site of radiation damage appears to lie chiefly in the endothelium. The endothelium is sloughed and the original endothelial space is replaced by collagen and mast cell infiltrates. Some capillaries are recanalized by new endothelial cells. Eventually these capillaries attain an appearance similar to that of the original capillary but with a slightly thickened endothelium and basement membrane. If the original capillary architecture is not maintained, massive fibrosis results. 2. The mast cell participates extensively in the repair of the radiation damage and is closely associated with collagen and new capillary formation. 3. It is stressed that the degree of damage occurring after a given dose of irradiation varies widely and that these observations were made on only small samples of lungs.								
Distribution of this document is unlimited. 11 SUPPLEMENTARY NOTES Distribution of this document is unlimited. 12 SPONSORING MILITARY ACTIVITY Bureau of Medizine and Surgery, Washington, D. C. 20390 and Defense Atomic Support Agency, Washington, D. C. 20301 13 ABSTRACI. Radiation doses of 2000 R were given to the left hemithorax of a group of 25 rats. At intervals of from one hour to one year following irradiation sections of the lung were examined with the electron microscope. The initial site of radiation damage appears to lie chiefly in the endothelium. The endothelium is sloughed and the original endothelial space is replaced by collagen and mast cell infiltrates. Some capillaries are recanalized by new endothelial cells. Eventually these capillaries attain an appearance similar to that of the original capillary but with a slightly thickened endothelium and basement membrane. If the original capillary architecture is not maintained, massive fibrosis results. 2. The mast cell participates extensively in the repair of the radiation damage and is closely associated with collagen and new capillary formation. 3. It is stressed that the degree of damage occurring after a given dose of irradiation varies widely and that these observations were made on only small samples of lungs.		96 OTHER REPORT	NC(S) (Any other numbers that may be assigned					
Distribution of this document is unlimited. 11 SUPPLEMENTARY NOTES 12 SPONSORING MILITARY ACTIVITY Bureau of Medicine and Surgery, Washington, D. C. 20390 and Defense Atomic Support Agency, Washington, D. C. 20301 13 ABSTRACI, Radiation doses of 2000 R were given to the left hemithorax of a group of 25 rats. At intervals of from one hour to one year following irradiation sections of the lung were examined with the electron microscope. The initial site of radiation damage appears to lie chiefly in the endothelium. The endothelium is sloughed and the original endothelial space is replaced by collagen and mast cell infiltrates. Some capillaries are recanalized by new endothelial cells. Eventually these capillaries attain an appearance similar to that of the original capillary but with a slightly thickened endothelium and basement membrane. If the original capillary architecture is not maintained, massive fibrosis results. 2. The mast cell participates extensively in the repair of the radiation damage and is closely associated with collagen and new capillary formation. 3. It is stressed that the degree of damage occurring after a given dose of irradiation varies widely and that these observations were made on only small samples of lungs.	•	this report)	,					
Distribution of this document is unlimited. 11 SUPPLEMENTARY NOTES 12 SPONSORING MILITARY ACTIVITY Bureau of Medicine and Surgery, Washington, D. C. 20390 and Defense Atomic Support Agency, Washington, D. C. 20301 13 ABSTRACI, Radiation doses of 2000 R were given to the left hemithorax of a group of 25 rats. At intervals of from one hour to one year following irradiation sections of the lung were examined with the electron microscope. The initial site of radiation damage appears to lie chiefly in the endothelium. The endothelium is sloughed and the original endothelial space is replaced by collagen and mast cell infiltrates. Some capillaries are recanalized by new endothelial cells. Eventually these capillaries attain an appearance similar to that of the original capillary but with a slightly thickened endothelium and basement membrane. If the original capillary architecture is not maintained, massive fibrosis results. 2. The mast cell participates extensively in the repair of the radiation damage and is closely associated with collagen and new capillary formation. 3. It is stressed that the degree of damage occurring after a given dose of irradiation varies widely and that these observations were made on only small samples of lungs.	đ							
Bureau of Medicine and Surgery, Washington, D. C. 20390 and Defense Atomic Support Agency, Washington, D. C. 20390 and Defense Atomic Support Agency, Washington, D. C. 20301 13 ABSTRACI. Radiation doses of 2000 R were given to the left hemithorax of a group of 25 rats. At intervals of from one hour to one year following irradiation sections of the lung were examined with the electron microscope. The initial site of radiation damage appears to lie chiefly in the endothelium. The endothelium is sloughed and the original endothelial space is replaced by collagen and mast cell infiltrates. Some capillaries are recanalized by new endothelial cells. Eventually these capillaries attain an appearance similar to that of the original capillary but with a slightly thickened endothelium and basement membrane. If the original capillary architecture is not maintained, massive fibrosis results. 2. The mast cell participates extensively in the repair of the radiation damage and is closely associated with collagen and new capillary formation. 3. It is stressed that the degree of damage occurring after a given dose of irradiation varies widely and that these observations were made on only small samples of lungs.	10 AVAILABILITY/LIMITATION NOTICES							
Bureau of Medicine and Surgery, Washington, D. C. 20390 and Defense Atomic Support Agency, Washington, D. C. 20301 13 ABSTRACI. Radiation doses of 2000 R were given to the left hemithorax of a group of 25 rats. At intervals of from one hour to one year following irradiation sections of the lung were examined with the electron microscope. The initial site of radiation damage appears to lie chiefly in the endothelium. The endothelium is sloughed and the original endothelial space is replaced by collagen and mast cell infiltrates. Some capillaries are recanalized by new endothelial cells. Eventually these capillaries attain an appearance similar to that of the original capillary but with a slightly thickened endothelium and basement membrane. If the original capillary architecture is not maintained, massive fibrosis results. 2. The mast cell participates extensively in the repair of the radiation damage and is closely associated with collagen and new capillary formation. 3. It is stressed that the degree of damage occurring after a given dose of irradiation varies widely and that these observations were made on only small samples of lungs.	Distribution of this document is unlimited.							
Bureau of Medicine and Surgery, Washington, D. C. 20390 and Defense Atomic Support Agency, Washington, D. C. 20301 13 ABSTRACI. Radiation doses of 2000 R were given to the left hemithorax of a group of 25 rats. At intervals of from one hour to one year following irradiation sections of the lung were examined with the electron microscope. The initial site of radiation damage appears to lie chiefly in the endothelium. The endothelium is sloughed and the original endothelial space is replaced by collagen and mast cell infiltrates. Some capillaries are recanalized by new endothelial cells. Eventually these capillaries attain an appearance similar to that of the original capillary but with a slightly thickened endothelium and basement membrane. If the original capillary architecture is not maintained, massive fibrosis results. 2. The mast cell participates extensively in the repair of the radiation damage and is closely associated with collagen and new capillary formation. 3. It is stressed that the degree of damage occurring after a given dose of irradiation varies widely and that these observations were made on only small samples of lungs.								
D. C. 20390 and Defense Atomic Support Agency, Washington, D. C. 20301 13 ABSTRACI. Radiation doses of 2000 R were given to the left hemithorax of a group of 25 rats. At intervals of from one hour to one year following irradiation sections of the lung were examined with the electron microscope. The initial site of radiation damage appears to lie chiefly in the endothelium. The endothelium is sloughed and the original endothelial space is replaced by collagen and mast cell infiltrates. Some capillaries are recanalized by new endothelial cells. Eventually these capillaries attain an appearance similar to that of the original capillary but with a slightly thickened endothelium and basement membrane. If the original capillary architecture is not maintained, massive fibrosis results. 2. The mast cell participates extensively in the repair of the radiation damage and is closely associated with collagen and new capillary formation. 3. It is stressed that the degree of damage occurring after a given dose of irradiation varies widely and that these observations were made on only small samples of lungs.	11 SUPPLEMENTARY NOTES	12 SPONSORING MILI	ITARY ACTIVITY					
Agency, Washington, D. C. 20301 13 ABSTRACI. Radiation doses of 2000 R were given to the left hemithorax of a group of 25 rats. At intervals of from one hour to one year following irradiation sections of the lung were examined with the electron microscope. The initial site of radiation damage appears to lie chiefly in the endothelium. The endothelium is sloughed and the original endothelial space is replaced by collagen and mast cell infiltrates. Some capillaries are recanalized by new endothelial cells. Eventually these capillaries attain an appearance similar to that of the original capillary but with a slightly thickened endothelium and basement membrane. If the original capillary architecture is not maintained, massive fibrosis results. 2. The mast cell participates extensively in the repair of the radiation damage and is closely associated with collagen and new capillary formation. 3. It is stressed that the degree of damage occurring after a given dose of irradiation varies widely and that these observations were made on only small samples of lungs.		· · · · · · · · · · · · · · · · · · ·						
of 25 rats. At intervals of from one hour to one year following irradiation sections of the lung were examined with the electron microscope. The initial site of radiation damage appears to lie chiefly in the endothelium. The endothelium is sloughed and the original endothelial space is replaced by collagen and mast cell infiltrates. Some capillaries are recanalized by new endothelial cells. Eventually these capillaries attain an appearance similar to that of the original capillary but with a slightly thickened endothelium and basement membrane. If the original capillary architecture is not maintained, massive fibrosis results. 2. The mast cell participates extensively in the repair of the radiation damage and is closely associated with collagen and new capillary formation. 3. It is stressed that the degree of damage occurring after a given dose of irradiation varies widely and that these observations were made on only small samples of lungs.								
of 25 rats. At intervals of from one hour to one year following irradiation sections of the lung were examined with the electron microscope. The initial site of radiation damage appears to lie chiefly in the endothelium. The endothelium is sloughed and the original endothelial space is replaced by collagen and mast cell infiltrates. Some capillaries are recanalized by new endothelial cells. Eventually these capillaries attain an appearance similar to that of the original capillary but with a slightly thickened endothelium and basement membrane. If the original capillary architecture is not maintained, massive fibrosis results. 2. The mast cell participates extensively in the repair of the radiation damage and is closely associated with collagen and new capillary formation. 3. It is stressed that the degree of damage occurring after a given dose of irradiation varies widely and that these observations were made on only small samples of lungs.								
sections of the lung were examined with the electron microscope. The initial site of radiation damage appears to lie chiefly in the endothelium. The endothelium is sloughed and the original endothelial space is replaced by collagen and mast cell infiltrates. Some capillaries are recanalized by new endothelial cclls. Eventually these capillaries attain an appearance similar to that of the original capillary but with a slightly thickened endothelium and basement membrane. If the original capillary architecture is not maintained, massive fibrosis results. 2. The mast cell participates extensively in the repair of the radiation damage and is closely associated with collagen and new capillary formation. 3. It is stressed that the degree of damage occurring after a given dose of irradiation varies widely and that these observations were made on only small samples of lungs.								
of radiation damage appears to lie chiefly in the endothelium. The endothelium is sloughed and the original endothelial space is replaced by collagen and mast cell infiltrates. Some capillaries are recanalized by new endothelial cells. Eventually these capillaries attain an appearance similar to that of the original capillary but with a slightly thickened endothelium and basement membrane. If the original capillary architecture is not maintained, massive fibrosis results. 2. The mast cell participates extensively in the repair of the radiation damage and is closely associated with collagen and new capillary formation. 3. It is stressed that the degree of damage occurring after a given dose of irradiation varies widely and that these observations were made on only small samples of lungs.		-						
sloughed and the original endothelial space is replaced by collagen and mast cell infiltrates. Some capillaries are recanalized by new endothelial cells. Eventually these capillaries attain an appearance similar to that of the original capillary but with a slightly thickened endothelium and basement membrane. If the original capillary architecture is not maintained, massive fibrosis results. 2. The mast cell participates extensively in the repair of the radiation damage and is closely associated with collagen and new capillary formation. 3. It is stressed that the degree of damage occurring after a given dose of irradiation varies widely and that these observations were made on only small samples of lungs.								
infiltrates. Some capillaries are recanalized by new endothelial cells. Eventually these capillaries attain an appearance similar to that of the original capillary but with a slightly thickened endothelium and basement membrane. If the original capillary architecture is not maintained, massive fibrosis results. 2. The mast cell participates extensively in the repair of the radiation damage and is closely associated with collagen and new capillary formation. 3. It is stressed that the degree of damage occurring after a given dose of irradiation varies widely and that these observations were made on only small samples of lungs.								
Eventually these capillaries attain an appearance similar to that of the original capillary but with a slightly thickened endothelium and basement membrane. If the original capillary architecture is not maintained, massive fibrosis results. 2. The mast cell participates extensively in the repair of the radiation damage and is closely associated with collagen and new capillary formation. 3. It is stressed that the degree of damage occurring after a given dose of irradiation varies widely and that these observations were made on only small samples of lungs.								
original capillary architecture is not maintained, massive fibrosis results. 2. The mast cell participates extensively in the repair of the radiation damage and is closely associated with collagen and new capillary formation. 3. It is stressed that the degree of damage occurring after a given dose of irradiation varies widely and that these observations were made on only small samples of lungs.								
2. The mast cell participates extensively in the repair of the radiation damage and is closely associated with collagen and new capillary formation. 3. It is stressed that the degree of damage occurring after a given dose of irradiation varies widely and that these observations were made on only small samples of lungs.								
damage and is closely associated with collagen and new capillary formation. 3. It is stressed that the degree of damage occurring after a given dose of irradiation varies widely and that these observations were made on only small samples of lungs.								
3. It is stressed that the degree of damage occurring after a given dose of irradiation varies widely and that these observations were made on only small samples of lungs. DD FORM 1/73								
of irradiation varies widely and that these observations were made on only small samples of lungs.								
samples of lungs.	,							
DD FORM 1/73			The state of the s					
DD FORM 1/173	-							
DD FORM 1/173								
DD FORM 1/173								
DD FORM 1/173								
DD FORM 1/173								
DD FORM 1/173								
DD FORM 1/173								
DD FORM 1/73								
UD 1 JAN 64 14/3	DD 1508M 1473							

UNCLASSIFIED
Security Classification

Security Classification

14 KEY WORDS	LINK A		LINK B		LINK C	
	ROLE	WT	ROLE	₩Ī	ROLE	#7
radiation injury lung capillary irradiation alveolar cells						

INSTRUCTIONS

- 1. ORIGINATING ACTIVITY: Enter the name and address of the centractor, subcontractor, grantee, Department of Defense activity or other organization (corporate author) issuing the report.
- 2a. REPORT SECURITY CLASSIFICATION: Enter the overall security classification of the report. Indicate whether "Restricted Data" is included. Marking is to be in accordance with appropriate security regulations.
- 25. GROUP: Automatic downgrading is specified in DoD Directive 5200.10 and Armed Forces Industrial Manual. Enter the group number. Also, when applicable, show that optional markings have been used for Group 3 and Group 4 as authorized.
- 3. REPORT TITLE: Enter the complete report title in all capital letters. Titles in all cases should be unclassified. If a meaningful title cannot be selected without classification, show title classification in all capitals in parenthesis immediately following the title.
- 4. DESCRIPTIVE NOTES: If appropriate, enter the type of report, e.g., interim, progress, summary, annual, or final. Give the inclusive dates when a specific reporting period is covered.
- 5. AUTHOR(S): Enter the name(s) of author(s) as shown on or in the report. Enter last name, first name, middle initial. If mulitary, show rank and branch of service. The name of the principal author is an absolute minimum requirement.
- 6. REPORT DATE. Enter the date of the report us day, month, year, or month, year. If more than one date appears on the report, use date of publication.
- 7a. TOTAL NUMBER OF PAGES: The total page count should follow normal pagination procedures, i.e., enter the number of pages containing information.
- 7b. NUMBER OF REFERENCES: Enter the total number of references cited in the report.
- 8a. CONTRACT OR GRANT NUMBER: If appropriate, enter the applicable number of the contract or grant under which the report was written.
- 8b, 8c, & 8d PROJECT NUMBER: Enter the apprecriate military department identification, such as project number, subproject number, system numbers, task number, etc.
- 9a. ORIGINATOR'S REPORT NUMBER(S): Enter the official report number by which the document will be identified and controlled by the originating activity. This number must be unique to this report.
- 9b. OTHER REPORT NUMBER(S): If the report has been assigned any other report numbers (either by the originator or by the sponsor), also enter this number(s)
- 10. AVAILABILITY/LIMITATION NOTICES: Enter any limitations on further dissemination of the report, other than those

imposed by security classification, using standard statements such as:

- (1) "Qualified requesters may obtain copies of this report from DDC."
- (2) "Foreign announcement and dissemination of this report by DDC is not authorized."
- (3) "U. S. Government agencies may obtain copies of this report directly from DDC. Other qualified DDC users shall request through
- (4) "U. S. military agencies may obtain copies of this report directly from DDC. Other qualified users shall request through
- (5) "All distribution of this report is controlled. Qualified DDC users shall request through

If the report has been furnished to the Office of Technical Services, Department of Commerce, for sale to the public, indicate this fact and enter the price, if known.

- 11. SUPPLEMENTARY NOTES: Use for additional explanatory notes.
- 12. SPONSORING MILITARY ACTIVITY: Enter the name of the departmental project office or laboratory sponsoring (paying for) the research and development. Include address.
- 13. ABSTRACT: Enter an abstract giving a brief and factual summary of the document indicative of the report, even though it may also appear elsewhere in the body of the technical report. If additional space is required, a continuation sheet shall be attached.

It is highly desirable that the abstract of classified reports be unclassified. Each paragraph of the abstract shall end with an indication of the military security classification of the information in the paragraph, represented as (TS), (S), (C), or (U).

There is no limitation on the length of the abstract. However, the suggested length is from 150 to 225 words.

14. KEY WORDS: Key words are technically meaningful terms or short phrases that characterize a report and may be used as index entries for cataloging the report. Key words must be selected so that no security classification is required. Identifiers, such as equipment model designation, trade name, military project code name, geographic location, may be used as key words but will be followed by an indication of technical context. The assignment of links, rales, and weights is optional.

DD .5884 1473 (BACK)

UNCLASSIFIED

Security Classification